

Expert Opinion

Reconsidering Routine Appendectomy in Ovarian Neoplasms: Implications for Diagnostic Staging

Abdullahi Mohammed^{1,2}, Zainab Ali Adamu*^{1,2}.

¹Department of Pathology, Faculty of Basic Clinical Sciences, College of Medical Sciences, Ahmadu Bello University, Zaria-Kaduna State, Nigeria. ²Department of Pathology, Ahmadu Bello University Teaching Hospital (ABUTH), P.M.B.06, Shika-Zaria, Kaduna State, Nigeria.

Abstract

***Correspondence:** Dr ADAMU Zainab A, Department of Pathology, Faculty of Basic Clinical Sciences, College of Medical Sciences, Ahmadu Bello University, Zaria, Kaduna State, Nigeria. Department of Pathology, Ahmadu Bello University Teaching Hospital (ABUTH), P.M.B.06, Shika-Zaria, Kaduna State, Nigeria Email Address- superzee@gmail.com.

How to Cite: Mohammed A, Adamu ZA. Reconsidering Routine Appendectomy in Ovarian Neoplasms: Implications for Diagnostic Staging. Niger Med J 2026; 67 (2): 3240-3246. <https://doi.org/10.71480/nmj.v67i2.1297>

Quick Response Code:



Dear Editor,

Although the current International Federation of Gynecology and Obstetrics (FIGO) guidelines permit omitting appendectomy if the organ appears macroscopically normal,^[1] this "visual-only" assessment lacks diagnostic validity in complex ovarian neoplasms. Preserving the appendix creates a "diagnostic vacuum", resulting in under-staging and diagnostic uncertainty. Amidst the ongoing debate regarding appendectomy during gynaecological surgeries, the necessity of an appendectomy is often unknown until the final pathology report.^[2,3] This letter highlights two scenarios where its absence almost hindered a definitive diagnosis.

Brief Background and Guidelines on the Current FIGO Recommendation on Cancer of the Ovary, Fallopian Tube, and Peritoneum: 2025 Update

In 2025, Renz *et al.* established the current global benchmark for staging ovarian, fallopian tube, and primary peritoneal cancers,^[1] shifting towards selective surgery to minimize morbidity. Under these standards, appendectomy is indicated only for mucinous tumours, pseudomyxoma peritonei, or grossly abnormal appendix (defined by increased diameter, discoloration, or visible nodules).^[4] This conservative posture relies on the statistically low rate of occult (microscopical) primary appendiceal tumours in a macroscopically normal appendix.^[5]

However, a critical clinical gap exists where intra-operative frozen section is unavailable. Without real-time histology, surgeons are unable to definitively distinguish mucinous from non-mucinous ovarian epithelial tumours during primary surgery. Omitting appendectomy based on a "grossly normal" appearance frequently necessitates a second, avoidable surgery for diagnostic validation and staging if a mucinous morphology is later confirmed. Consequently, lack of immediate diagnostics transforms conservative surgery into a pathway of increased morbidity and delayed staging, often leaving the primary site as "undesignated" when definitive identification is impossible.^[4,6,7]

Brief Background of the College of American Pathologists (CAP) Current Cancer Protocol (2024) for the Examination of Specimens from Patients with Primary Tumours of the Ovary, Fallopian Tube, or Peritoneum.

The College of American Pathologists (CAP) Cancer Protocol (Version 1.5.0.0, June 2024), aligned with National Comprehensive Cancer Network [NCCN] guidelines, establishes the mandatory framework for pathological evaluation and synoptic reporting of ovarian, fallopian tube, and primary peritoneal neoplasms. Central to this protocol is the requirement that the "Primary Site" (Note C) be explicitly identified.^[8] The guidelines acknowledge a significant historical shift in diagnostic practice, where the determination of the primary site was often based simply on the "dominant mass" encountered during surgery. However, the CAP protocol emphasizes that this historical reliance on organ size frequently resulted in extra-ovarian primary sites, such as those originating in the appendix or other gastrointestinal primaries, being mistakenly identified as primary ovarian or peritoneal neoplasms. The most dangerous diagnostic hurdle in ovarian mucinous neoplasms is the "maturation phenomenon" or "mimicry study," where metastatic low-grade appendiceal mucinous neoplasm (LAMN) to the ovary histologically mimics a primary ovarian mucinous cystadenoma or carcinoma.^[9,10] These cases are often missed without examining the appendiceal source. For the pathologists, the absence of the appendix, the most common site of metastatic origin for most pelvic tumours presents a critical diagnostic and documentation challenge. While CAP technically allows for "undesignated" or "unknown" primary site categories, it strongly advises against their use. Instead, CAP protocol encourages using validated algorithms and criteria such as the Seidman or Yemelyanoava Algorithms, and Hart- Norris Criteria in differentiating primary bilateral ovarian tumours from metastatic ovarian tumours.^[11, 12, 13] In the absence of a histological negative from the appendix, pathologists are unable to fulfill the mandate for a primary definitive site with absolute certainty. (Table 1) shows a comparison of recommendations and protocols for Appendectomy in ovarian neoplasms.

Table 1: Comparison of the Recommendations for Appendectomy in Ovarian Neoplasms

S/No	Feature	FIGO (Surgical/Clinical Recommendations) ^[1]	CAP v1.5.0.0 (Pathological Protocol) ^[8]
1	Primary Focus	Clinical/Surgical Staging and Management Protocol (focuses on the extent of spread to determine the FIGO stage, immediate treatment and survival)	Diagnostic Validation (determining definitive site of origin for accurate synoptic report)
2.	Evaluation Method of the Appendix	Gross/Visual Inspection (decisions are made based on the intra-operative gross appearance of the appendix)	Microscopical Validation (requires histological evidence to rule-out mimics and avoid the undesignated label)
3.	Determination of Origin or Primary Site	Pre-operative Imaging and Intra-operative findings (often relies on pre-operative images and intra-operative examination especially the “ <i>dominant mass</i> ” to decide the surgical approach)	Disagrees with the Historical “Dominant Mass” Rule (requires microscopical proof to avoid misidentifying appendiceal or GI metastases as ovarian primaries)
4.	The Role of Appendectomy	Selective (viewed as an extra procedure. Appendectomy is performed only if it appears grossly abnormal or the presence of histologically confirmed ovarian mucinous neoplasms via frozen section or presence pseudomyxoma peritonei to avoid unnecessary morbidity)	Diagnostic Proof (viewed as the necessary “ <i>negative control</i> ” to “rule-out” metastases and fulfill the mandate of ruling out a GI primary and avoiding the “ <i>undesignated</i> ” label)
5.	Significance of Bilaterality	Stage IB indicator or Possible Metastases (seen as a sign of advanced stage disease or appendiceal and other GI metastases)	Bilateralism as a Major “Red Flag” (seen as a sign of possible metastases especially in ovarian mucinous neoplasms, making microscopical examination of appendix a functional necessity for a definitive primary search)
6.	Maturation Phenomenon	Not Factored (normal looking appendix is assumed to be disease free)	Major Diagnostic Pitfall (Recognizes that metastatic appendiceal tumours can mature into benign looking cystic ovarian mass such as ovarian mucinous cystadenoma)
7.	Handling Uncertainty	Clinically Acceptable (to treat based on the most likely origin)	Strongly Advised Against (protocol advises pathologists to avoid the “ <i>undesignated</i> ” or “ <i>unknown</i> ” primary category)
8.	End Goal	Optimizing patient survival and treatment protocol.	To provide a validated and definitive primary site for accurate synoptic reporting and cancer registry data.
9.	Consequence of Omission	No immediate surgical consequence if the patient is staged based on visible disease.	The pathologists are prevented from fulfilling the mandate to definitively rule out an appendiceal primary.

*Abbreviations: College of American Pathologists– CAP, Gastrointestinal – GI, International Federation of Gynecology and Obstetrics- FIGO.

Diagnostic Challenges in Ovarian Mucinous and Seromucinous Tumours

The diagnostic intersection of the ovary and appendix remains one of the most significant challenges in surgical pathology and gynaecological oncology. When a mucinous tumour is identified, the pathologist must determine if it is a primary ovarian neoplasm or a metastasis from a LAMN or other gastrointestinal sources. A multidisciplinary diagnostic gap lies between the coordination of the gynaecological oncologists and the pathologists.

The Morphological Ambiguity: A histomorphological overlap makes primary ovarian and metastatic mucinous/seromucinous tumours indistinguishable histologically. Primary ovarian mucinous tumours typically show a “benign- to-borderline-to-invasive” progression; without these precursor areas, extensive sampling or appendectomy is required. Appendiceal metastasis often presents as bilateral ovarian surface implants with signet ring cells.^[11] Also, a histological challenge is the concept of stromal invasion, while expansile/confluent (non-destructive) invasion suggests a primary tumour, infiltrative (destructive) stromal invasion with associated stromal desmoplasia is typical of metastasis.^[11, 12, 14, 15] Furthermore, right-sided LAMN may mimic an ovarian mucinous borderline tumour (OMBT) histologically, necessitating an appendectomy. Some appendiceal tumours may have endocervical-like cells rather than the classical intestinal-type, and this may mimic a seromucinous carcinoma.^[16]

The Clinical and Algorithmic challenge: In situations where morphology is not sufficient, surgeons and pathologists rely on validated algorithms, especially for mucinous tumours such as the Seidman Algorithm (macroscopical) that utilizes the rule of bilateralism, size and presence of ascites. While seromucinous carcinomas are biologically mullerian, they present a significant intra-operative diagnostic challenge due to their frequent bilaterality, involvement of the ovarian surface and smaller sizes, which is a feature shared with metastatic appendiceal neoplasms.^[15, 16] The lack of performing an appendectomy based on the preliminary suspicion of a seromucinous differentiation may lead to the risk of missing an occult appendiceal primary.

Illustrative Cases Highlighting the Problem

Case 1 (The Mucinous Morphology): A 65-year-old grand multiparous, postmenopausal woman presenting with a five-month history of abdominal pain, swelling, easy satiety, and significant weight loss. Clinical examination confirmed gross abdominal distension and bilateral mobile adnexal masses. Computed tomography scan revealed multiloculated hypodense ovarian masses and a normal gastrointestinal tract, including the appendix, even though imaging does not definitively exclude a microscopical or occult appendiceal primary. Patient underwent a total abdominal hysterectomy, bilateral salpingo-oophorectomy and omentectomy without an appendectomy. Intra-operatively, massive ascites and omental metastasis were observed. Gross examination revealed massive 19 cm and 12 cm ovarian tumours. Histological confirmation of primary bilateral low-grade ovarian mucinous carcinoma required extensive sampling to identify precursor areas and morphological algorithms. Patient is currently on follow-up, and information on chemotherapy is unavailable at the time of this report.

Case 2 (The Seromucinous Morphology): A 55-year-old grand multiparous, postmenopausal, known diabetic woman who presented with an eight-month history of abdominal swelling, pain and weight loss. She had no history suggestive of endometriosis or family history of gynaecological malignancy. Clinical examination revealed a wasted patient with gross abdominal distension, while an ultrasound scan showed complex adnexal masses. The Cancer Antigen 125 (CA125) level was markedly elevated [110µ/ml -normal reference value = 0-35 µ/ml]. Patient underwent a total abdominal hysterectomy, bilateral salpingo-oophorectomy and omentectomy without an appendectomy. Intra-operatively, bilateral solid-to-cystic masses, multiple peritoneal nodules, and massive serous ascites were observed. Gross examination revealed 9 x 7 x 6 cm and 9.5 x 8 x 6 cm multilocular cystic masses with excrescences. Histological confirmation of primary bilateral seromucinous ovarian carcinoma required extensive sampling to identify precursor

areas. The patient had an uneventful postoperative recovery, and she is on follow-up to commence platinum-based chemotherapy. Figure 1 shows the histological features of these tumours.

Implications for Staging and Treatment

Routine appendectomy is a surgical necessity for precise staging and treatment of ovarian neoplasms. Histologically excluding an appendiceal primary resolves diagnostic uncertainty and ensures the correct management path. [11,12] Staging accuracy depends on distinguishing primary ovarian tumours from appendiceal metastasis; a macroscopically normal appendix may harbor microscopic disease, leading to the risk of under-staging a metastatic cancer as a Stage I ovarian primary. [17,18] Accurate staging dictates therapeutic decisions, as ovarian and appendiceal malignancies require different chemotherapy regimens. [19,20] Initial appendectomy prevents the morbidity of secondary surgeries and eliminates treatment delays, ensuring patients receive effective, site-specific therapy immediately for optimal outcomes.

Suggested Reconsideration of Appendectomy Practice in Ovarian Neoplasms

The surgical management of ovarian neoplasms necessitates a formal reconsideration of appendectomy practice, transitioning the procedure from an elective adjunct to a mandatory histologically negative control. This proposed procedural shift is clinically paramount to achieve definitive diagnostic validation and ensure therapeutic precision in accordance with NCCN and European Society of Medical Oncology (ESMO) guidelines. Standardizing routine appendectomy as a primary surgical requirement effectively prevents the risk of misclassifying the primary origin and under-staging. Finally, the appendix acts as a “*pathological anchor*” and a critical negative control required to exclude a gastrointestinal primary with certainty.

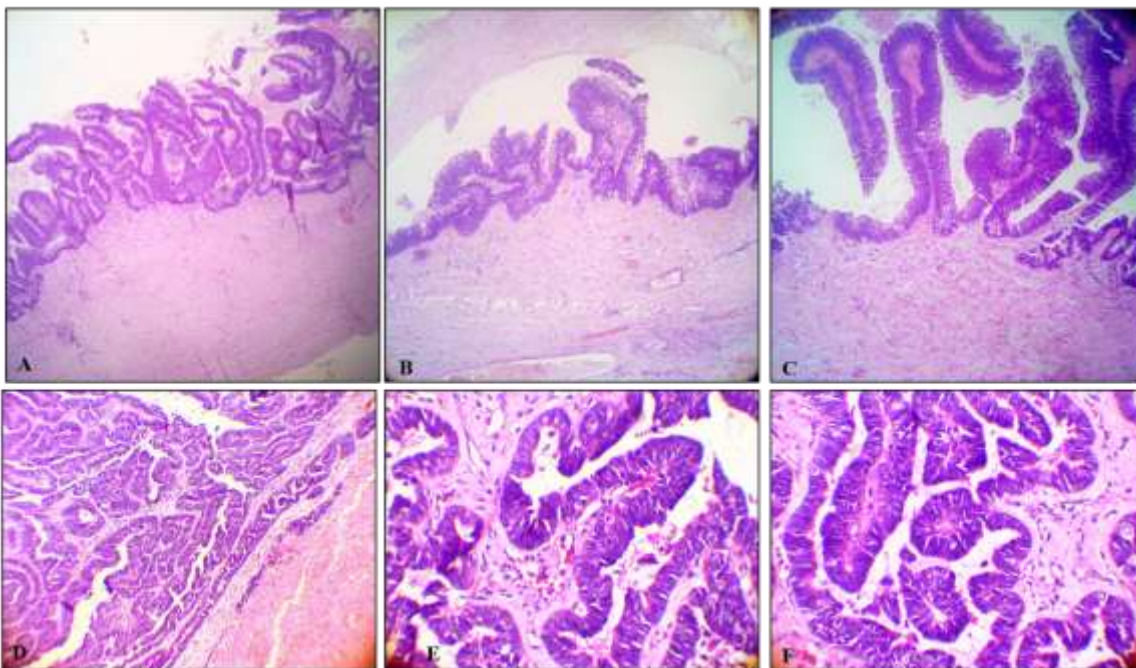

Figure 1 [A, B, C, D]: Haematoxylin and Eosin-Stained Histological Features of Mucinous and Seromucinous Ovarian Carcinomas

Declaration/Disclosure Section

Acknowledgement: Nil

Source(s) of support: Nil financial support

Conflicting Interest: Nil

Institutional Review Board (IRB) & Ethical Approval Number: Not applicable for this report. In accordance with the institutional policy, formal ethical clearance is not required for a Letter to the Editor.

Authorship Criteria: AM, ZAA- 1) Substantial contributions to conceptualization and design. 2) Initial drafting of the article, critical review for important intellectual content; and 3) Final approval of the version to be published.

Declaration of Patient's Consent: We authors certify that we have obtained all appropriate patient consent forms. In the form, the patients have given their consent for all clinical information to be reported in the journal. The patients understand that their names and initials will not be published, and due efforts will be made to conceal their identity.

Declaration of Helsinki: The study was conducted according to the principles of the Helsinki Declaration.

Availability of Research Data: The authors are available and ready to supply the data upon any requests through the corresponding author.

References

1. Renz A, Friedlander M, Berek JS. Cancer of the ovary, fallopian tube, and peritoneum: 2025 update. *Int. J. Gynecol. Obstet.* 2025; 171(Suppl. 1):6-35. <https://doi.org/10.1002/jgo.70282>.
2. Badiner N, Mirzadeh A, Sword L, Herberger M, Butler H, Yao Ruofan *et al.* Take it or leave it? Incidental appendectomy at the time of gynecologic oncology laparotomy. *Gynecol Oncol Rep.* 2025; 61:101926. <https://doi.org/10.1016/j.gore.2025.101926>.
3. Ozcan A, Toz E, Turan V, Sahin C, Kopuz A, Ata C *et al.* Should we remove the normal- looking appendix during operations for borderline mucinous ovarian neoplasms? A retrospective study of 129 cases. *Int. J. Surg.* 2015; 18:99-103. <https://doi.org/10.1016/j.ijsu.2015.04.043>.
4. Berek JS, Renz M, Kehoe S, Kumar L, Friedlander M. Cancer of the ovary, fallopian tube, and peritoneum: 2021 update. *Int. J. Gynecol. Obstet.* 2021; 155(Suppl. 1):61-85. <https://doi.org/10.1002/ijgo.13878>
5. Peeyananjarassri K, Nanthamongkolkul K, Jiamset I, Chusook W, Boonyapipat S, Buhachat R. Impact of appendectomy of a grossly normal appendix on the survival outcomes of mucinous ovarian carcinomas in a tertiary hospital. *Int J Gynaecol Obstet.* 2023;162(1):317-324. <https://doi.org/10.1002/ijgo.14689>.
6. Berek JS, Friedlander M, Hacker NF. Epithelial ovarian, fallopian tube, and peritoneal cancer. In: Berek JS, Hacker NF, Eds. *Berek and Hacker's Gynecologic Oncology*, 7th ed. Wolter Kluwer Health; 2020.
7. Scully RE, Young RH, Clements PB. Tumours of the ovary, maldeveloped gonads, fallopian tube, and broad ligaments. *Atlas of Tumour Pathology*. Third series. Armed Forces Institute of Pathology;1998.
8. College of American Pathologists. Protocol for the examination of specimens from patients with primary tumours of the ovary, fallopian tube, or peritoneum. Version 1.5.0.0. June 2024.

9. Young RH, Scully RE. Metastatic tumours in the ovary: a problem-oriented approach and review of the recent literature. *Semin Diagn Pathol.* 1991;8(4):250-276.
10. Kindie EA, Addisu GD, Tadesse EN, Addis NA, Yigzaw GS. Low-grade appendiceal mucinous neoplasm mimicking malignant ovarian tumour: a case report. *Int J Surg Case Rep.* 2025; 126:110767. <https://doi.org/10.1016/j.ijscr.2024.110767>.
11. Seidman JD, Kurman RJ, Ronnett BM. Primary and metastatic mucinous adenocarcinomas in the ovaries: incidence in routine practice with a new approach to improve intraoperative diagnosis. *Am J Surg Pathol.* 2003 27:985–993.
12. Hart WR, Norris HJ. Borderline and malignant mucinous tumours of the ovary. Histologic criteria and clinical behaviour. *Cancer.* 1973; 31(5): 1031-1045. doi: 10: 1002/1097. 0142(197305) 31:5<1031: aid. cncr2820310501>3.0.co;2-7. PMID: 4735836.
13. Yemelyanova AV, Vang R, Judson K, Wu LS, Ronnett BM. Distinction of primary and metastatic mucinous tumours involving the ovary: analysis of size and laterality data by primary site with re-evaluation of an algorithm for tumour classification. *Am J Surg Pathol.* 2008;32(1):128-138.
14. Crum CP, Nucci MR, Howitt BE. Tumours of the female genital tract. In: Fletcher CDM, ed. *Diagnostic Histopathology of Tumours.* 5th ed. Elsevier; 2020:1184-1317.
15. Nucci MR, Howitt BE, Matias-Guiu X. Tumours of the ovary. In: International Agency for Research on Cancer (IARC); WHO Classification of Tumours Editorial Board, ed. *Female Genital Tumours.* 5th ed.; 2020:12-154. WHO Classification of Tumours; vol 4.
16. Talia KL, Parra-Herran C, McCluggage WG. Ovarian mucinous and seromucinous neoplasms: problematic aspects and modern diagnostic approach. *Histopathology.* 2021;80(1):255-278. <https://doi.org/10.1111/his.14399>.
17. Lee KR, Young RH. The distinction between primary and metastatic mucinous carcinomas of the ovary: gross and histologic findings in 50 cases. *Am J Surg Pathol.* 2003;27(3):281-292. <https://doi.org/10.1097/00000478-200303000-00001>.
18. Khalid S, El-Masry N, Goldin RD, El-Bahrawy M. Primary lesions of the appendix in patients undergoing surgery for gynaecological tumours. *Int J Surg Pathol.* 2025;33(7):1615-1623. <https://doi.org/10.1177/10668969251333119>.
19. National Comprehensive Cancer Network. NCCN Clinical Practice Guidelines in Oncology: Ovarian Cancer, Including Fallopian Tube Cancer and Primary Peritoneal Cancer. Version 1.2024. National Comprehensive Cancer Network;2024.
20. Gonzalez- Martin A, Harter P, Leary A, Lorusso D, Miller RE, Pothuri B. Newly diagnosed and relapsed epithelial ovarian cancer: ESMO Clinical Practice Guideline for diagnosis, treatment and follow-up. *Ann Oncol.* 2023 ;34(10):833-848. <https://doi.org/10.1016/j.annonc.2023.07.011>.